

Case Report

Malignant melanotic nerve sheath tumor with *PRKAR1A*, *KMT2C*, and *GNAQ* mutations

Merryl Terry¹, Kristina Wakeman¹, Brian J. Williams^{2,4}, Donald M. Miller^{3,4}, Müge Sak⁵, Zied Abdullaev⁶, Marwil C. Pacheco¹, Kenneth Aldape⁶, Norman L. Lehman^{1,4,5}

¹ Department of Pathology and Laboratory Medicine, University of Louisville, Louisville, KY, USA

² Department of Neurological Surgery, University of Louisville, Louisville, KY, USA

³ Department of Internal Medicine, University of Louisville, Louisville, KY, USA

⁴ The Brown Cancer Center, University of Louisville, Louisville, KY, USA

⁵ Department of Biochemistry and Molecular Genetics, University of Louisville, Louisville, KY, USA

⁶ Laboratory of Pathology, Center for Cancer Research, National Cancer Institute, Bethesda, MD, USA

Corresponding author:

Norman L. Lehman · Department of Pathology and Laboratory Medicine · Brown Cancer Center · Department of Biochemistry and Molecular Genetics · University of Louisville · 505 South Hancock Street · Louisville, KY 40202 · USA
nllehman1@gmail.com

Submitted: 03 April 2022 · Accepted: 12 August 2022 · Copyedited by: Jeffrey Nirschl · Published: 26 August 2022

Abstract

Malignant melanotic nerve sheath tumor (MMNST) is a rare and potentially aggressive lesion defined in the 2021 WHO Classification of Tumors of the Central Nervous System. MMNST demonstrate overlapping histologic and clinical features of schwannoma and melanoma. MMNST often harbor *PRKAR1A* mutations, especially within the Carney Complex. We present a case of aggressive MMNST of the sacral region in a 48-year-old woman. The tumor contained *PRKAR1A* frameshift pR352Hfs*89, *KMT2C* splice site c.7443-1G>T and *GNAQ* p.R183L missense mutations, as well as *BRAF* and *MYC* gains. Genomic DNA methylation analysis using the Illumina 850K EpicBead chip revealed that the lesion did not match an established methylation class; however, uniform manifold approximation and projection (UMAP) placed the tumor very near, or with, schwannomas. The tumor expressed PD-L1, and the patient was treated with radiation and immune checkpoint inhibitors following *en bloc* resection. Although she had symptomatic improvement, she suffered early disease progression with local recurrence, and distant metastases, and died 18 months after resection. It has been suggested that the presence of *GNAQ* mutations can differentiate leptomeningeal melanocytic neoplasms and uveal melanoma from MMNST. This case and others demonstrate that *GNAQ* mutations may exist in malignant nerve sheath tumors; that *GNAQ* and *PRKAR1A* mutations are not always mutually exclusive and that neither can be used to differentiate MMNST or MPNST from all melanocytic lesions.

Keywords: Malignant melanotic nerve sheath tumor, MMNST, Psammomatous melanotic schwannoma, Nerve sheath tumor, Pigmented epithelioid melanocytoma, *PRKAR1A*, *KMT2C*, *GNAQ*, Case report

Introduction

Malignant melanotic nerve sheath tumors (MMNSTs) are rare neoplasms formerly known as melanotic schwannoma [1] and sometimes melanotic *malignant peripheral nerve sheath tumor* (MPNST). They are renamed in the 2021 WHO CNS tumor classification [2] to better reflect their potentially aggressive nature and align with the 2020 WHO soft tissue nomenclature [3]. MMNST often carry an inactivating mutation in the protein kinase A inhibitory subunit gene *protein kinase cAMP-dependent type I regulatory subunit alpha* (*PRKAR1A*) on chromosome 17p22-24, which acts as a tumor suppressor [3, 4]. MMNST occur in some patients with Carney Complex, a rare syndrome associated with *PRKAR1A* mutation, cardiac and skin myxomas, endocrine and gonadal neoplasms, variable endocrine manifestations such as Cushing syndrome or acromegaly, increased lentigines, and a type of blue nevus known as *pigmented epithelioid melanocytoma* [5, 6]. We present a case of an aggressive sacral MMNST in a woman which demonstrated *PRKAR1A*, *KMT2C*, and *GNAQ* mutations, *BRAF* and *MYC* copy number gains, and PD-L1 overexpression. We also compare histologic, genetic, and clinical features of conventional schwannomas, MMNST, MPNST, and melanoma.

Case Report

A 48-year-old female developed severe lower back and right buttock pain with right thigh numbness over a period of one year. She also reported difficulty urinating and defecating. Her past medical history included endometriosis, hypothyroidism, and multinodular goiter. On examination, she had saddle anesthesia and urinary retention. Computed tomography (CT) demonstrated a right sacral mass with posterior bony destruction. No local regional lymphadenopathy was appreciated. Magnetic resonance imaging (MRI) revealed a 7.8 x 8.6 cm heterogeneously enhancing mass with a large soft tissue component (**Figure 1**).

CT-guided core needle biopsy showed a pigmented malignant spindle cell neoplasm. The main histological differential diagnosis was metastatic melanoma, primary CNS melanoma and MMNST. Positron-emission computed tomography (PET/CT) demonstrated that the sacral mass was centered on the right S2 nerve root, with anterior and posterior soft tissue extensions, and a large lytic component in the right posterior ilium. There was no evidence of metastatic disease.

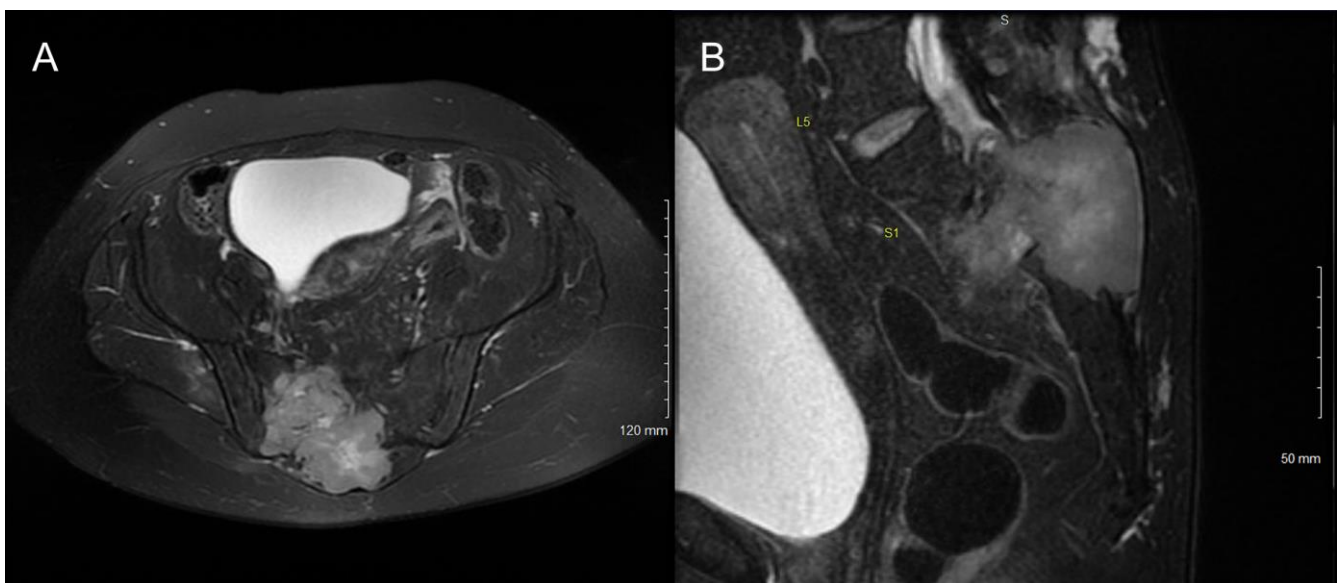

Figure 1: Tumor imaging. (A). Axial and (B). sagittal T2 MRI of the pelvis demonstrating an intermediate to brightly heterogeneously enhancing mass in the right sacrum and soft tissue with bony destruction.

A trans-abdominal, stage I procedure for high sacrectomy, with colectomy and colostomy was performed. This was followed one week later by *en bloc* resection and sacrectomy with L3-pelvis posterior spinal instrumentation and fusion, and flap reconstruction. Intraoperative pathology revealed a pigmented spindle cell, malignant tumor involving the surgical margin. Additional tissue was excised with grossly negative margins.

Pathology

The resected tumor was 9.0 x 8.5 x 7.0 cm in dimension, centered in soft tissue, and eroded into adjacent bone. It was relatively circumscribed, heavily pigmented with a “black tar” appearance, and partly covered by a thin fibrous membrane. (Figure 2A-B). Microscopically, the cells were arranged in

sheets, lobules, and fascicles (Figure 3A-D). [Click here to view the full virtual slide.](#) Large areas of necrosis were present (Figure 3A). Most tumor cells were spindle- to epithelioid-shaped with oval nuclei, vesicular chromatin, and prominent nucleoli (Figure 3E). Up to 18 mitotic figures were counted in ten 400X fields. Scattered melanin was identified within tumor cells and melanophages (Figure 3B and 3F). Focal areas showed Verocay-like nuclear palisading. Some areas contained highly pleomorphic cells demonstrating eosinophilic intranuclear pseudoinclusions (Figure 3F). The tumor was surrounded by a pseudocapsule containing neurofilament-immunoreactive normal ganglion cells and nerve tissue (Figures 3B-C and 4A). Multiple areas of pseudocapsular and lymphovascular invasion were noted. Occasional psammoma bodies were seen within the pseudocapsule adjacent to the tumor.

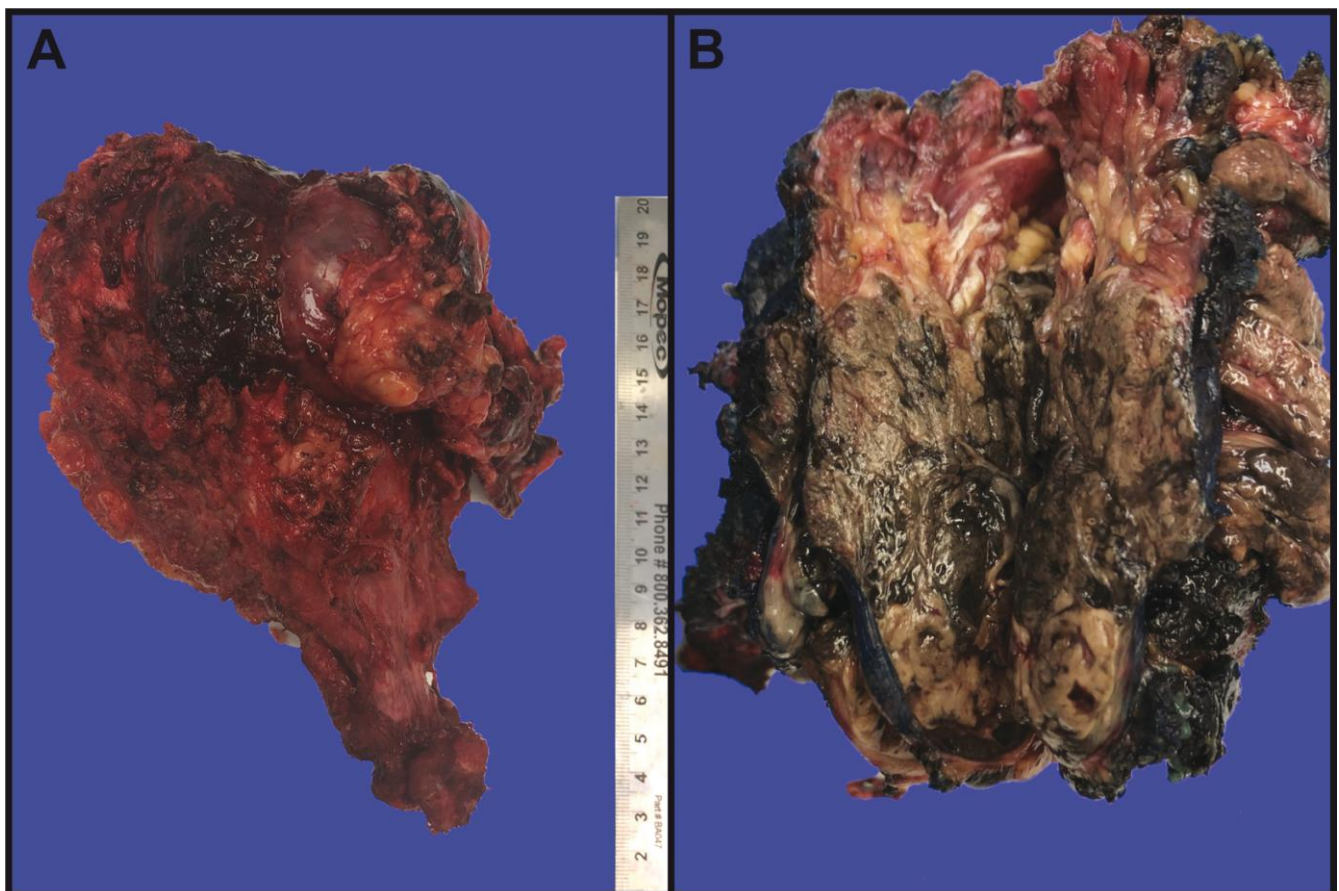

Figure 2: Gross sacrectomy specimen. (A). Lateral view, displaying a well-circumscribed tumor involving soft tissue and bone. (B). After inking the specimen blue, sectioning the tumor revealed the typical black “dried tar” appearance of cut surfaces.

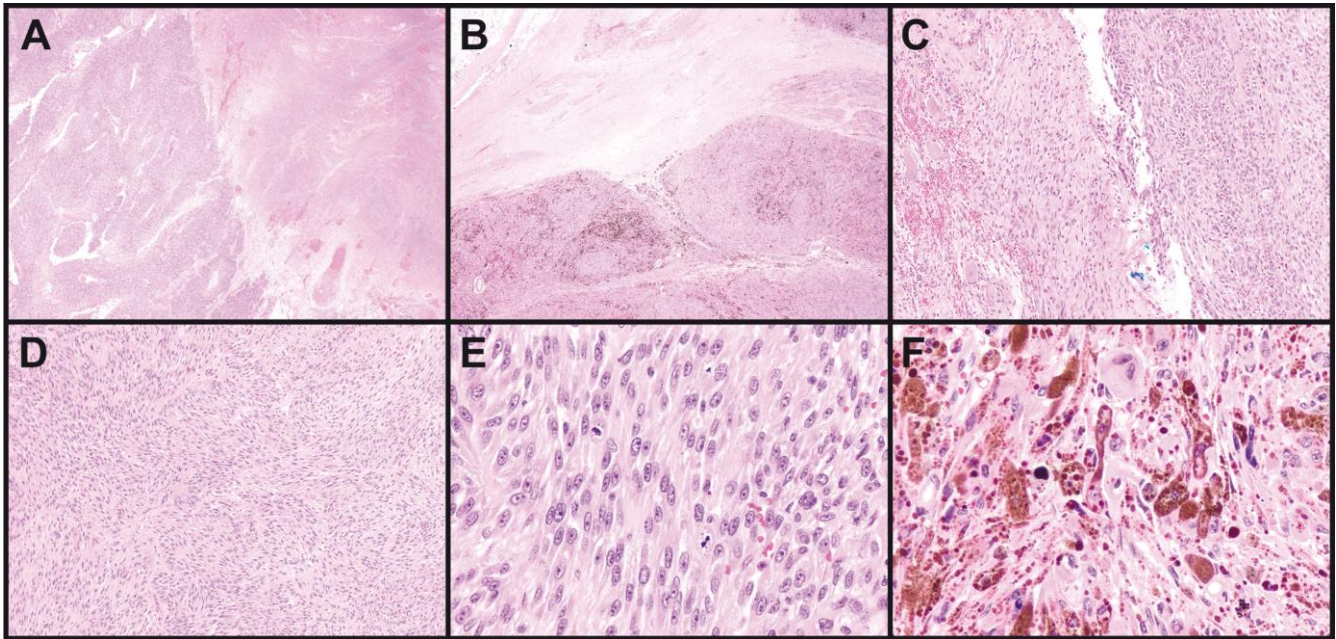

Figure 3: Tumor histology. (A). Geographic necrosis comprised approximately 30-40% of sampled tumor areas. (B). The tumor was lobular, pigmented, and surrounded by a pseudocapsule containing benign nerve elements. (C). The pseudocapsule incorporated benign ganglion cells (left). Some tumor areas were deceptively bland (right). (D). Most tumor areas contained spindled cells in a fascicular and vaguely nodular arrangement. (E). Nucleoli were prominent and mitoses were abundant. (F). Some areas were highly pleomorphic and/or demonstrated nuclear pseudoinclusions. Magnification: A-B, 20X; C-D, 100X; E-F 400X.

[Click here to view the full virtual slide.](#)

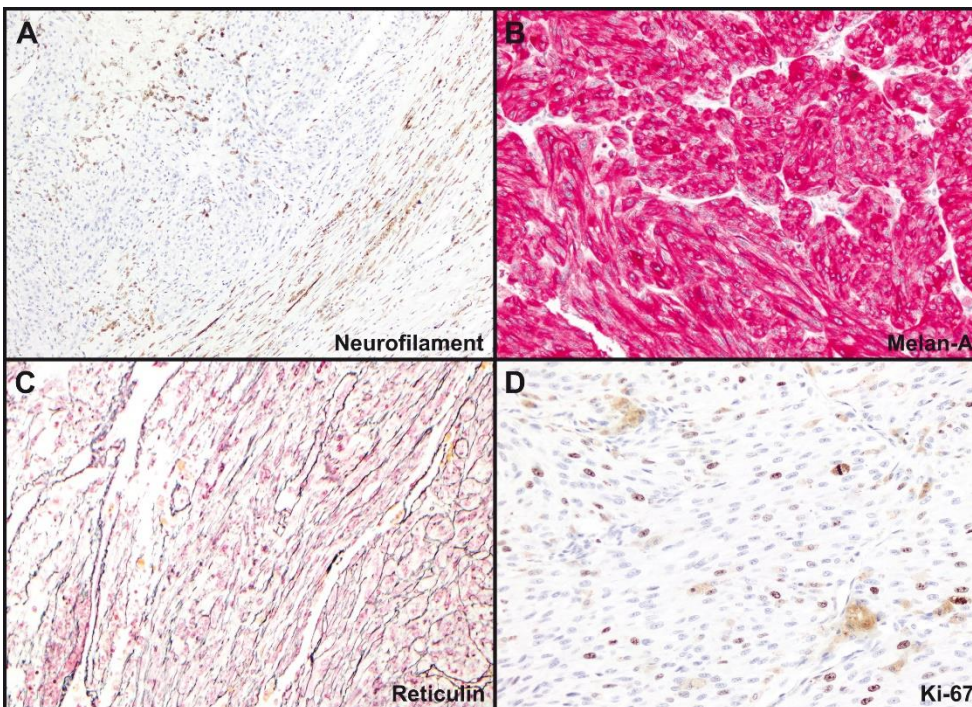

Figure 4: Tumor immunohistochemistry and reticulin stain. (A). Neurofilament-immunoreactive entrapped nerve elements within the tumor (upper left) and ganglion cells and axons within the pseudocapsule (lower right). (B). Diffuse positivity for Melan-A. (C). Pericellular and lobular reticulin staining. (D). Ki-67 immunohistochemical staining. Magnification: A, 40X; B-D, 200X.

Tumor cells were diffusely immunopositive for SOX10, HMB-45, and Melan-A (**Figure 4B**). S100 was positive in scattered cells. Cytokeratins AE1/AE3, BRAF-V600E, and PAX-8 immunostains were negative. INI1 (*SMARCB1*) was positive in tumor cell nuclei. Reticulin stain diffusely highlighted spindle tumor cell-associated basement membranes and showed focal lobular staining of small groups of epithelioid cells (**Figure 4C**). Ki-67 labeling was 5-10% in most areas and up to 20% focally (**Figure 4D**). PD-L1 was detected by immunohistochemistry (clone ZR3; PD-L1 expression score 2, detection cut-off score ≥ 1).

Next generation sequencing (NeoGenomics NeoTYPE Analysis Discovery Profile) and fluorescence *in situ* hybridization (NeoTYPE Discovery Solid Tumor FISH Panel) were performed on formalin-fixed paraffin-embedded (FFPE) tumor. Two predicted inactivating mutations were detected: a lysine methyltransferase 2c (*KMT2C*) splice site mutation (c.7443-1G>T) and a *PRKAR1A* frameshift mutation (c.1055del, p.R352Hfs*89). Additionally, a pathogenic missense mutation (c.548G>T, p.R183L) was identified in the G protein subunit alpha q (*GNAQ*) [7]. Missense variants of unknown significance were

detected in *AKT2* (c.1013T>G, p.V338G), *KMT2C* (c.7015A>G, p.N2339D) and *SETD2* (c.65C>G, p.T22S). *NF1* gene mutation was not detected. FISH demonstrated additional copies of *BRAF* (>2F, 52.0%; negative <25.1%) and *MYC* (3F, 30.0%; negative <16.2%), consistent with gains of *BRAF* (7q34) or chromosome 7 and *MYC* (8q24) or chromosome 8.

Genomic DNA methylation analysis was performed on FFPE tissue using the Illumina Infinium Methylation EPIC BeadChip 850K microarray [8]. Methylation data was uploaded to the German Cancer Research Center (DKFZ) methylation-based classification platform for central nervous system tumors (www.molecularneuropathology.org). Results did not match any existing tumor methylation class (calibration scores < 0.9). Chromosome copy number analysis confirmed chromosome 7 and 8 gains, as well as gains of 6p, 6q, 11, 12, 18, and 20p, and loss of 1p, 16q, 17, 20q, and 22q, among other changes (**Figure 5A**). Uniform manifold approximation and projection (UMAP) dimensional reduction analysis comparing the tumor methylation data to the DKFZ brain tumor reference cohort [8] placed the tumor very near, or within, the schwannoma/melanotic schwannoma group (**Figure 5B**).

A





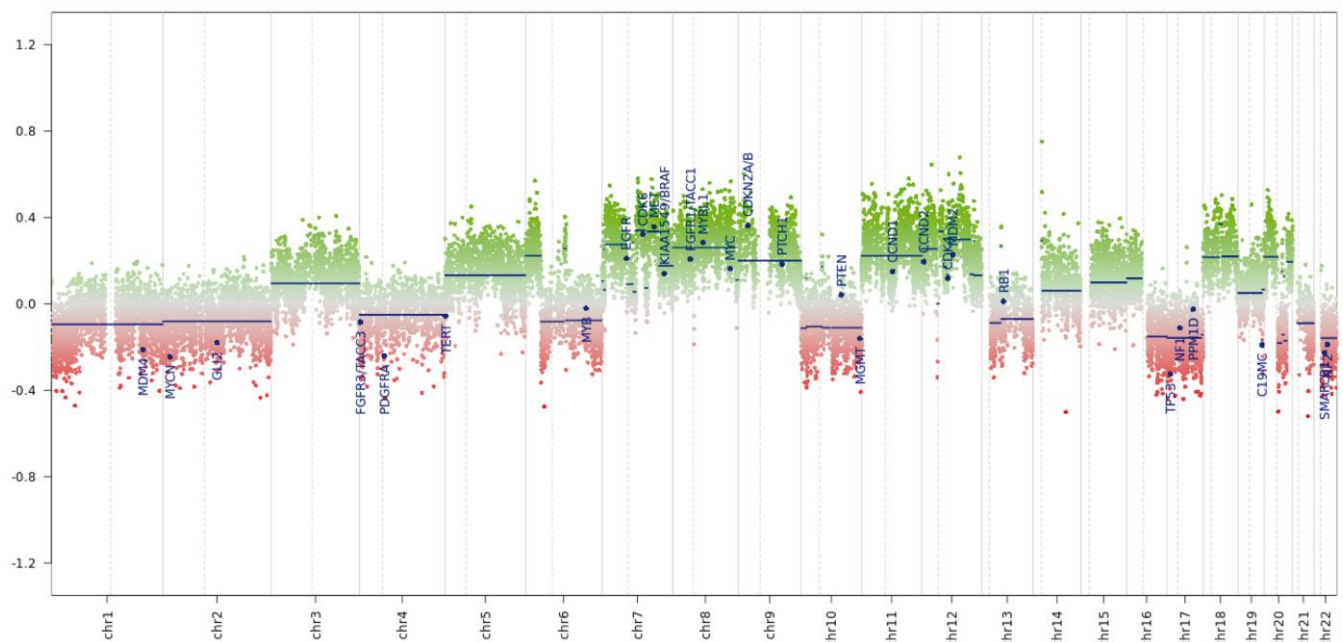

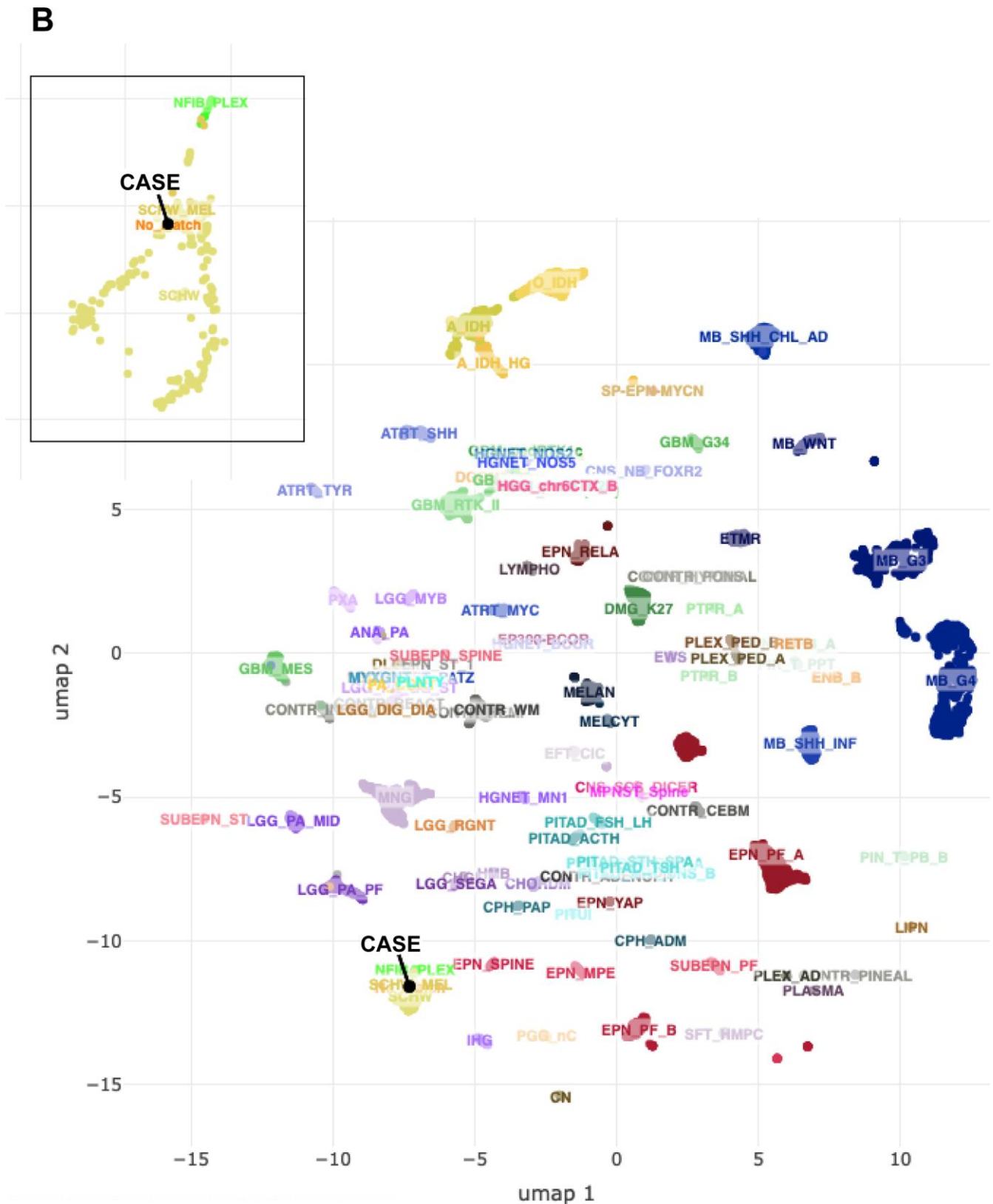

Adjuvant therapy and Follow-up:

Postoperatively, the patient received 5940 cGy radiation in 33 fractions to her pelvis. She then received three cycles of pembrolizumab. The fourth cycle was withheld due to autoimmune hepatitis. The patient had a dramatic improvement in pain from a visual analogue scale (VAS) pain score of 8-10/10 to 2-3/10. Her Karnofsky performance score was 90. CT scans five months after surgery demonstrated a new enhancing lesion of the pericardium, new gluteal mass, and new lytic lesions in the T2 and L2 vertebra and the left acetabulum. Positron-emission tomography (PET) showed these and multiple rib lesions. Core needle biopsy of the right gluteal muscle confirmed tumor recurrence. Six months after surgery, immunotherapy with ipilimumab and nivolumab was initiated. She completed her fourth cycle three months later. CT showed new and worsening osseous metastases, as well as innumerable sub-centimeter pulmonary metastases, and enlargement of the pericardial mass. Spinal MRI revealed a pathologic fracture of T2. The patient was hospitalized with right-sided radiculopathy and underwent surgical stabilization of T2 followed by radiation to residual T2 tumor. She also developed a 3.6 cm right frontal calvarial lesion, which was irradiated. The patient was then treated with doxorubicin. She had further progression at C2 three months after spinal surgery. The patient elected for hospice care and died one month later (18 mo after primary resection).

Discussion

MMNST are slightly more common in females (1.4:1 female to male) [3]. They are most often located paraspinally or in the gastrointestinal tract, but also occur at other sites [9, 10]. Their average age of presentation is 33.2 years for sporadic tumors and 22.5 years within the Carney complex. Grossly, MMNST are typically solitary, partially circumscribed or encapsulated, and heavily pigmented [2]. They range from 0.5 cm to 25 cm in diameter, but most exceed 5 cm [10]. MMNST are associated with nerves or soft tissue and may erode bone. True intraosseous examples are rare [11]. Microscopically, they are comprised of short fascicles or sheets of polygonal or spindled cells with a syncytial appearance.

Vague tumor cell palisading or whorling may be evident [2]. Pigment is variable. Nuclei are typically round to ovoid with nuclear grooves, pseudoinclusions, and/or prominent nucleoli. Marked pleomorphism and nuclear hyperchromasia may be present [12]. Associated vessels are usually capillary-like. Psammoma bodies are present in ~50% of cases. Psammomatous variants may contain lipoma-like fat accumulation and occur more often in Carney complex [6, 11]. Residual ganglion cells may be identified in paraspinal examples.

MMNST usually strongly express S100 and melanocyte markers (SOX10, HMB45, Melan-A, and tyrosinase) [13]. Although, examples of S100 patchy-positivity or S100-negative tumors have been reported [2, 13, 14]. Ultrastructurally, tumor cells exhibit both Schwann cell and melanocyte features, *i.e.*, elaborate cytoplasmic processes, premelanosomes, and melanosomes [2, 10, 12]. Mitotic rate is the only histologic feature found to be predictive of clinical outcome. In one study, a mitotic rate of >2/10 HPF correlated with metastases ($P=0.008$) [34]. However, >50% of tumors that eventually metastasized did not show increased mitoses.

MMNST are biologically distinct from conventional schwannoma. MMNST tend to occur in posterior spinal nerves and ganglia, while schwannomas additionally may involve other nerves, including cranial nerves. The peak age of MMNST onset is a decade younger than for schwannoma [12]. Unlike the latter, MMNST generally lack Antoni A and B regions and hyalinized blood vessels histologically. Gene expression profiling has shown significant differences between MMNST, melanoma, and schwannoma [13]. MMNST exhibited downregulation of genes involved in Schwann cell function, *e.g.*, *PMP22*, *PMP2*, and *MPZ*, while genes related to melanin synthesis were upregulated in MMNST compared to schwannoma.

In contrast to MMNST, conventional MPNST usually arise from peripheral nerves or extraneural soft tissue and are commonly seen in neurofibromatosis type 1 (NF1) [2], while MMNST only rarely occurs in NF1 [10, 15]. MPNST histologic features include monomorphic spindle cells with broad, intersecting, herringbone fascicles, alternating hyper- and hypocellular areas, a high mitotic count, and ge-

ographic necrosis [2]. MPNST also generally lack pigment and are negative for melanotic markers. Reported gene alterations in MPNST include *NF1*, *CDKN2A*, *CDKN2B*, *TP53*, *TYK2*, *EED*, and *SUZ12* mutations and deletions, and *EGFR*, *PDGFRA*, and *MET* amplification [2, 16]. The uncommon epithelioid variant of MPNST arises from a pre-existing schwannoma and harbors *SMARCB1* mutations [9, 11], whereas *SMARCB1* has been reported to be intact in MMNST [13].

Distinguishing MMNST from melanoma can be difficult. Both may demonstrate spindled or epithelioid cells with pigment, violaceous macronucleoli, and positivity for S100 and melanocytic markers [9]. A lower Ki-67 labeling index may be suggestive of MMNST [2]. Extensive collagen IV or reticulin basement membrane staining supports Schwannian differentiation. A lobular/clustered tumor cell arrangement with syncytial-like cytology, psammoma bodies, and fat accumulation may also help distinguish MMNST from melanoma [9].

The genetics of MMNST are not completely defined. The majority of tumors are sporadic. *PRKAR1A* mutations and loss of *PRKAR1A* protein expression are seen in most cases and should prompt a search for other findings of the Carney complex [3, 4]. A complex karyotype including 22q monosomy, recurrent losses involving chromosomes 1, 2, 21, and 17p, trisomy 6p, and ring chromosome 11 have been described in MMNST [3, 4, 10, 17]. Melanoma typically shows 6p and 8q gains and 11q loss [17, 18]. MPNST exhibits gains of chromosomes 2, 7p, 8q, 14 and 17q, and loss of 9p, 11q, 13q, 17p, 18 and 22q [11, 19]. Schwannoma also shows 17p and 22q loss. This case thus exhibits reported karyotypic changes overlapping MMNST, MPNST, and schwannoma (8q gain, and 1p, 17p, and 22q loss), and MMNST and melanoma (6p and 8q gains) (**Figure 5A**).

The case also demonstrates gene aberrations not previously ascribed to MMNST, namely, *BRAF* copy number gain and *KMT2C* splice site, and *GNAQ* R183L missense mutations. *BRAF* V600E mutations, not gains, are found in cutaneous melanoma and pigmented epithelioid melanocytoma [20]. Notably, the latter also may harbor *PRKAR1A* aberrations [21] or loss of heterozygosity [22]. *GNAQ* codon Q209 mutations are reported in leptomeningeal

melanocytic neoplasms, uveal melanoma, and pigmented epithelioid melanocytoma [20, 21, 23, 24]. *GNAQ* variants have also been described in a malignant transformed schwannoma (*GNAQ* T96S) [25] and an *NF1*-associated MPNST (*GNAQ* Y101X stop gain) [16] (Angela Hirbe, personal communication, July 2022). Therefore, unlike previously suggested for MMNST [2, 23], neither *GNAQ* nor *PRKAR1A* mutations can be relied on to differentiate MMNST or MPNST from melanocytic lesions. Although, *PRKAR1A* and *GNAQ* mutations coexist in the MMNST described herein, we found no other documentation of their coexistence in the entities discussed above [16, 20, 21, 23, 24, 25]. However, in an important study comparing MMNSTs to melanocytic lesions, only exon 5 of *GNAQ* containing the Q209 codon was sequenced [23]. Thus, in that study *GNAQ* codon T96, Y101, and R183 hotspot mutations within exons 2 and 4, respectively, could not have been detected.

GNAQ mRNA tissue distribution is greatest in the brain [26]. A propensity for *GNAQ* mutations in neoplasms of other neuroectoderm/neural crest-derived tissues, *i.e.*, melanocytes and nerves, is thus not surprising. However, *GNAQ* is also important in vascular development. *GNAQ* R183L occurs in brain endothelial cells of Sturge-Weber syndrome [27]. *GNAQ* R183L and R183Q mutations have been identified in capillary malformations [7, 28, 29] and *GNAQ* Q209 mutations in other benign vascular lesions [30]. Additional tissues also highly express *GNAQ* and *GNAQ* mutations may occur in endocrine tumors and other neoplasms [31].

Achieving long-term survival in MMNST is hampered by its tendency to metastasize and recur, and its propensity to involve the spine or other structures, which preclude complete surgical resection [32]. One study reports a 20-year remission rate of 67% with total resection [33]. However, Torres-Mora et al [13] reported MMNST local recurrence and metastatic rates of 35% and 44%, respectively (mean follow-up 55 mo), with 73% of metastases occurring in <4 years. Metastases are typically to the lung and pleura. Radical resection with or without radiation and/or chemotherapy is the mainstay of treatment. Although, radiation has not shown a clear benefit [12]. A few reports using traditional chemotherapeutics, *e.g.*, carboplatin and

etoposide, showed low response rates and no survival benefit [14].

While immune checkpoint inhibitors are commonly used in cutaneous melanoma, their use in MMNST is not well-established. This patient with documented PD-L1 expression was treated with the checkpoint inhibitors pembrolizumab, ipilimumab, and nivolumab with pain improvement, but no objective response in disease progression. Bajpai *et al.*, however, described a patient with recurrent and metastatic MMNST who underwent multiple surger-

ies, external beam radiation, and nivolumab treatment [34]. Ipilimumab was added after disease recurrence. The authors reported a survival of 51 months from initial diagnosis and 35 months after the start of checkpoint inhibitor therapy. Vining *et al.* described a patient with retrocaval MMNST who experienced decreased pain and disease stabilization with pembrolizumab prior to resection [35]. Thus, the use of immune checkpoint inhibitors in MMNST is limited to three reported cases, nevertheless, they suggest some evidence that they may provide symptomatic improvement and clinical response in some PD-L1-positive MMNST patients.

References

1. Louis DN, Ohgaki H, Wiestler OD, Cavenee WK, World Health Organization, International Agency for Research on Cancer (2016) Tumours of the Cranial and Paraspinal Nerves. WHO Classification of Tumours of the Central Nervous System. Revised 4th edn. International Agency For Research On Cancer, Lyon, 213-230
2. WHO Classification of Tumours Editorial Board (2021) Cranial and paraspinal nerve tumours. WHO Classification of Tumours: Central Nervous System Tumours. 5th edn. International Agency For Research On Cancer, Lyon, France, 259-279
3. WHO Classification of Tumours Editorial Board (2020) Peripheral nerve sheath tumours. WHO Classification of Tumours: Soft Tissue and Bone Tumours. 5th edn. International Agency For Research On Cancer, Lyon, France, 226-260
4. Wang L, Zehir A, Sadowska J, Zhou N, Rosenblum M, Busam K, Agaram N, Travis W, Arcila M, Dogan S, Berger MF, Cheng DT, Ladanyi M, Nafa K, Hameed M (2015) Consistent copy number changes and recurrent PRKAR1A mutations distinguish Melanotic Schwannomas from Melanomas: SNP-array and next generation sequencing analysis. *Genes Chromosomes Cancer* 54:463-471. <https://doi.org/10.1002/gcc.22254>
5. Louis DN, Perry A, Wesseling P, Brat DJ, Cree IA, Figarella-Branger D, Hawkins C, Ng HK, Pfister SM, Reifenberger G, Soffiotti R, von Deimling A, Ellison DW (2021) The 2021 WHO Classification of Tumors of the Central Nervous System: A summary. *Neuro Oncol* 23:1231-1251. <https://doi.org/10.1093/neuonc/noab106>
6. Carney JA (1990) Psammomatous melanotic schwannoma. A distinctive, heritable tumor with special associations, including cardiac myxoma and the Cushing syndrome. *Am J Surg Pathol* 14:206-222. <https://doi.org/10.1097/0000478-199003000-00002>
7. National Center for Biotechnology Information. ClinVar; [VCV001285390.1], <https://www.ncbi.nlm.nih.gov/clinvar/variation/VCV001285390.1> (accessed April 22, 2022).
8. Capper D, Jones DTW, Sill M, Hovestadt V, Schrimpf D, Sturm D, Koelsche C, Sahm F, Chavez L, Reuss DE, Kratz A, Wefers AK, Huang K, Pajtler KW, Schweizer L, Stichel D, Olar A, Engel NW, Lindenberg K, Harter PN, Braczynski AK, Plate KH, Dohmen H, Garvalov BK, Coras R, Holsken A, Hewer E, Bewerunge-Hudler M, Schick M, Fischer R, Beschorn R, Schittenhelm J, Staszewski O, Wani K, Varlet P, Pages M, Temming P, Lohmann D, Selt F, Witt H, Milde T, Witt O, Aronica E, Giangaspero F, Rushing E, Scheurlen W, Geisenberger C, Rodriguez FJ, Becker A, Preusser M, Haberler C, Bjerkvig R, Cryan J, Farrell M, Deckert M, Hench J, Frank S, Serrano J, Kannan K, Tsirogos A, Bruck W, Hofer S, Brehmer S, Seiz-Rosenhagen M, Hanggi D, Hans V, Rozsnoki S, Hansford JR, Kohlhof P, Kristensen BW, Lechner M, Lopes B, Mawrin C, Ketter R, Kulozik A, Khatib Z, Heppner F, Koch A, Jouvret A, Keohane C, Muhleisen H, Mueller W, Pohl U, Prinz M, Benner A, Zapotka M, Gottardo NG, Driever PH, Kramm CM, Muller HL, Rutkowski S, von Hoff K, Fruhwald MC, Gnekow A, Fleischhack G, Tippelt S, Calaminus G, Monoranu CM, Perry A, Jones C, Jacques TS, Radlwimmer B, Gessi M, Pietsch T, Schramm J, Schackert G, Westphal M, Reifenberger G, Wesseling P, Weller M, Collins VP, Blumcke I, Bendszus M, Debus J, Huang A, Jabado N, Northcott PA, Paulus W, Gajjar A, Robinson GW, Taylor MD, Jaunmuktane Z, Ryzhova M, Platten M, Unterberg A, Wick W, Karajannis MA, Mittelbronn M, Acker T, Hartmann C, Aldape K, Schuller U, Buslei R, Lichter P, Kool M, Herold-Mende C, Ellison DW, Hasselblatt M, Snuderl M, Brandner S, Korshunov A, von Deimling A, Pfister SM (2018) DNA methylation-based classification of central nervous system tumours. *Nature* 555:469-474. <https://doi.org/10.1038/nature26000>
9. Perry A, Brat DJ (2018) Practical Surgical Neuropathology : A Diagnostic Approach. Elsevier, Philadelphia, PA
10. Alexiev BA, Chou PM, Jennings LJ (2018) Pathology of melanotic schwannoma. *Arch Pathol Lab Med* 142:1517-1523. <https://doi.org/10.5858/arpa.2017-0162-RA>
11. Rodriguez FJ, Folpe AL, Giannini C, Perry A (2012) Pathology of peripheral nerve sheath tumors: diagnostic overview and update on selected diagnostic problems. *Acta Neuropathol* 123:295-319. <https://doi.org/10.1007/s00401-012-0954-z>
12. Mees ST, Spieker T, Eltze E, Brockmann J, Senninger N, Bruewer M (2008) Intrathoracic psammomatous melanotic schwannoma associated with the Carney complex. *Ann Thorac Surg* 86:657-660. <https://doi.org/10.1016/j.athoracsur.2008.02.007>
13. Torres-Mora J, Dry S, Li X, Binder S, Amin M, Folpe AL (2014) Malignant melanotic schwannian tumor: a clinicopathologic, immunohistochemical, and gene expression profiling study of 40 cases, with a proposal for the reclassification of "melanotic schwannoma". *Am J Surg Pathol* 38:94-105. <https://doi.org/10.1097/PAS.0b013e3182a0a150>

14. Watson JC, Stratakis CA, Bryant-Greenwood PK, Koch CA, Kirschner LS, Nguyen T, Carney JA, Oldfield EH (2000) Neurosurgical implications of Carney complex. *J Neurosurg* 92:413-418. <https://doi.org/10.3171/jns.2000.92.3.0413>
15. Rodriguez FJ, Stratakis CA, Evans DG (2012) Genetic predisposition to peripheral nerve neoplasia: diagnostic criteria and pathogenesis of neurofibromatosis, Carney complex, and related syndromes. *Acta Neuropathol* 123:349-367. <https://doi.org/10.1007/s00401-011-0935-7>
16. Hirbe AC, Kaushal M, Sharma MK, Dahiya S, Pekmezci M, Perry A, Gutmann DH (2017) Clinical genomic profiling identifies TYK2 mutation and overexpression in patients with neurofibromatosis type 1-associated malignant peripheral nerve sheath tumors. *Cancer* 123:1194-1201. <https://doi.org/10.1002/cncr.30455>
17. Italiano A, Michalak S, Soulie P, Peyron AC, Pedeutour F (2011) Trisomy 6p and ring chromosome 11 in a melanotic schwannoma suggest relation to malignant melanoma rather than conventional schwannoma. *Acta Neuropathol* 121:669-670. <https://doi.org/10.1007/s00401-011-0820-4>
18. Hoglund M, Gisselsson D, Hansen GB, White VA, Sall T, Mitelman F, Horsman D (2004) Dissecting karyotypic patterns in malignant melanomas: temporal clustering of losses and gains in melanoma karyotypic evolution. *Int J Cancer* 108:57-65. <https://doi.org/10.1002/ijc.11558>
19. Mertens F, Dal Cin P, De Wever I, Fletcher CD, Mandahl N, Mitelman F, Rosai J, Rydholm A, Sciort R, Tallini G, van Den Berghe H, Vanni R, Willen H (2000) Cytogenetic characterization of peripheral nerve sheath tumours: a report of the CHAMP study group. *J Pathol* 190:31-38. [https://doi.org/10.1002/\(SICI\)1096-9896\(200001\)190:1<31::AID-PATH505>3.0.CO;2-#](https://doi.org/10.1002/(SICI)1096-9896(200001)190:1<31::AID-PATH505>3.0.CO;2-#)
20. Isales MC, Mohan LS, Quan VL, Garfield EM, Zhang B, Shi K, Arva N, Beaubier N, Yazdan P, White K, Taxter TJ, Gerami P (2019) Distinct genomic patterns in pigmented epithelioid melanocytoma: A molecular and histologic analysis of 16 cases. *Am J Surg Pathol* 43:480-488. <https://doi.org/10.1097/PAS.0000000000001195>
21. Cohen JN, Joseph NM, North JP, Onodera C, Zembowicz A, LeBoit PE (2017) Genomic analysis of pigmented epithelioid melanocytomas reveals recurrent alterations in PRKAR1A, and PRKCA genes. *Am J Surg Pathol* 41:1333-1346. <https://doi.org/10.1097/PAS.0000000000000902>
22. Zembowicz A, Knoepp SM, Bei T, Stergiopoulos S, Eng C, Mihm MC, Stratakis CA (2007) Loss of expression of protein kinase a regulatory subunit 1alpha in pigmented epithelioid melanocytoma but not in melanoma or other melanocytic lesions. *Am J Surg Pathol* 31:1764-1775. <https://doi.org/10.1097/PAS.0b013e318057faa7>
23. Kusters-Vandeveldel HV, van Engen-van Grunsven IA, Kusters B, van Dijk MR, Groenen PJ, Wesseling P, Blokx WA (2010) Improved discrimination of melanotic schwannoma from melanocytic lesions by combined morphological and GNAQ mutational analysis. *Acta Neuropathol* 120:755-764. <https://doi.org/10.1007/s00401-010-0749-z>
24. Onken MD, Worley LA, Long MD, Duan S, Council ML, Bowcock AM, Harbour JW (2008) Oncogenic mutations in GNAQ occur early in uveal melanoma. *Invest Ophthalmol Vis Sci* 49:5230-5234. <https://doi.org/10.1167/iovs.08-2145>
25. Havik AL, Bruland O, Miletic H, Poulsen L, Scheie D, Fugleholm K, Lund-Johansen M, Knappskog PM (2022) Genetic alterations associated with malignant transformation of sporadic vestibular schwannoma. *Acta Neurochir (Wien)* 164:343-352. <https://doi.org/10.1007/s00701-021-05062-0>
26. Uhlen M, Fagerberg L, Hallstrom BM, Lindskog C, Oksvold P, Mardinoglu A, Sivertsson A, Kampf C, Sjostedt E, Asplund A, Olsson I, Edlund K, Lundberg E, Navani S, Szgyarto CA, Odeberg J, Djureinovic D, Takanen JO, Hober S, Alm T, Edqvist PH, Berling H, Tegel H, Mulder J, Rockberg J, Nilsson P, Schwenk JM, Hamsten M, von Feilitzen K, Forsberg M, Persson L, Johansson F, Zwahlen M, von Heijne G, Nielsen J, Ponten F (2015) Proteomics. Tissue-based map of the human proteome. *Science* 347:1260419. <https://doi.org/10.1126/science.1260419>
27. Huang L, Couto JA, Pinto A, Alexandrescu S, Madsen JR, Greene AK, Sahin M, Bischoff J (2017) Somatic GNAQ mutation is enriched in brain endothelial cells in Sturge-Weber syndrome. *Pediatr Neurol* 67:59-63. <https://doi.org/10.1016/j.pediatrneurol.2016.10.010>
28. Couto JA, Huang L, Vivero MP, Kamitaki N, MacLellan RA, Mulliken JB, Bischoff J, Warman ML, Greene AK (2016) Endothelial cells from capillary malformations are enriched for somatic GNAQ mutations. *Plast Reconstr Surg* 137:77e-82e. <https://doi.org/10.1097/PRS.0000000000001868>
29. Diociaiuti A, Rotunno R, Pisaneschi E, Cesario C, Carnevale C, Condorelli AG, Rollo M, Di Cecca S, Quintarelli C, Novelli A, Zambruno G, El Hachem M (2022) Clinical and molecular spectrum of sporadic vascular malformations: A single-center study. *Biomedicine* 10. <https://doi.org/10.3390/biomedicine10061460>
30. Jansen P, Muller H, Lodde GC, Zaremba A, Moller I, Sucker A, Paschen A, Esser S, Schaller J, Gunzer M, Standl F, Bauer S, Schadendorf D, Mentzel T, Hadaschik E, Griewank KG (2021) GNA14, GNA11, and GNAQ mutations are frequent in benign but not malignant cutaneous vascular tumors. *Front Genet* 12:663272. <https://doi.org/10.3389/fgene.2021.663272>
31. Parish AJ, Nguyen V, Goodman AM, Murugesan K, Frampton GM, Kurzrock R (2018) GNAS, GNAQ, and GNA11 alterations in patients with diverse cancers. *Cancer* 124:4080-4089. <https://doi.org/10.1002/cncr.31724>
32. Vallat-Decouvelaere AV, Wassef M, Lot G, Catala M, Moussalam M, Caruel N, Mikol J (1999) Spinal melanotic schwannoma: a tumour with poor prognosis. *Histopathology* 35:558-566. <https://doi.org/10.1046/j.1365-2559.1999.00786.x>
33. Sordia JA, Golden TR (2016) Current discoveries and management of psammomatous melanotic schwannoma. *Journal of Cancer and Tumor International* 3:1-7. <https://doi.org/10.9734/JCTI/2016/23786>
34. Bajpai J, Kapoor A, Jalali R, Gounder MM (2021) Checkpoint inhibitors and radiotherapy in refractory malignant melanocytic schwannoma with Carney complex: first evidence of efficacy. *BMJ Case Rep* 14. <https://doi.org/10.1136/bcr-2020-240296>
35. Vining CC, Hsu PJ, Miller A, Olson DJ, Gajewski TF, Pytel P, Bauer BS, Millis MJ, Roggin KK (2021) Novel response to neoadjuvant anti-PD1 therapy for a patient with retrocaval melanotic schwannoma. *Melanoma Res* 31:92-97. <https://doi.org/10.1097/CMR.0000000000000711>